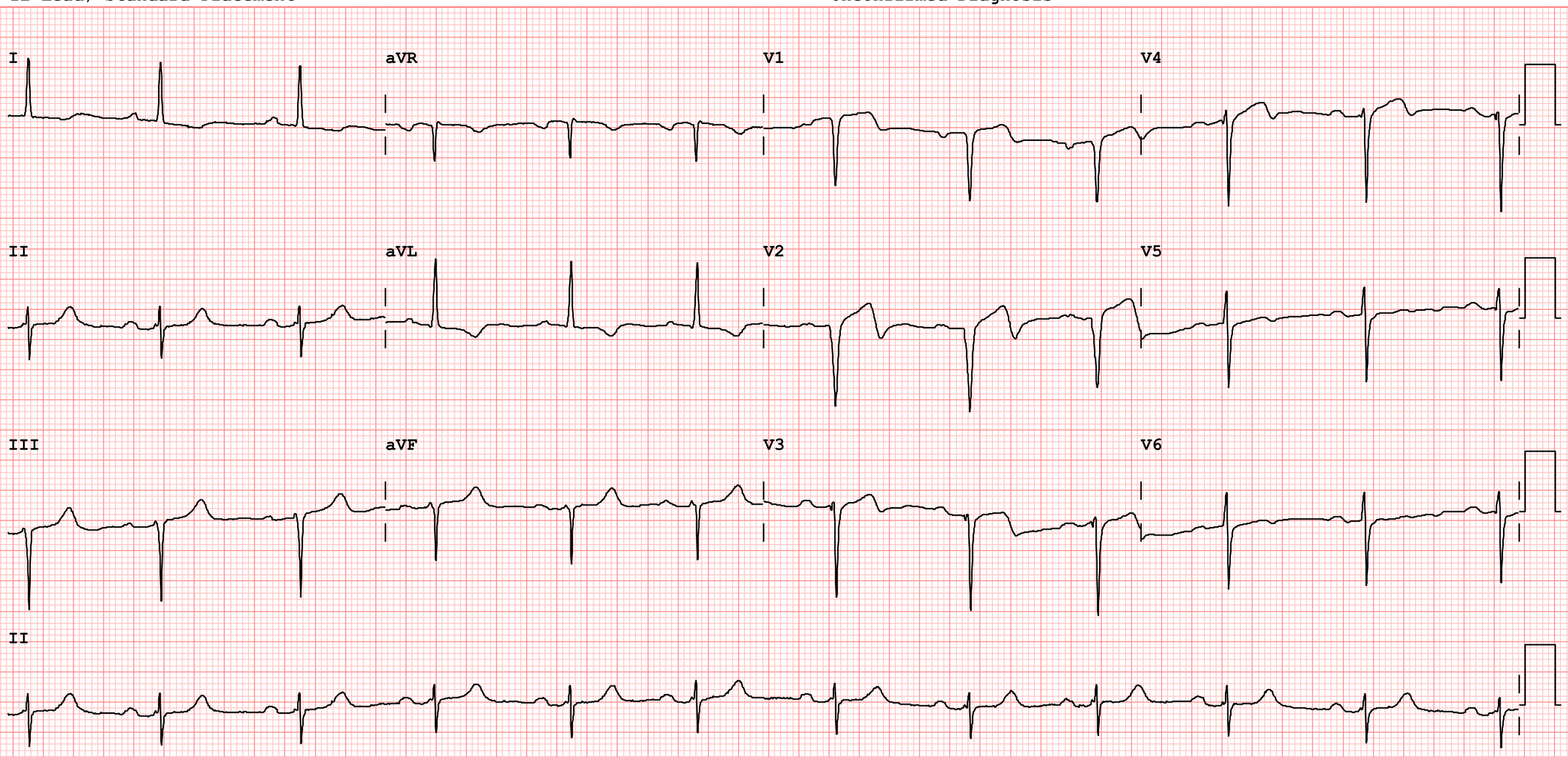
LINGALA RAMCHANDRAREDDY 02/03/2024 13:48:51

88 Years Male SRINIVASA HEART CENTRE,HNK,WGL.

Rate	68	. SINUS OR ECTOPIC ATRIAL RHYTHM	P axis (-45,135)
RR	882	. BORDERLINE PROLONGED PR INTERVAL	PR >212, V-rate 50- 90
PR	217	. INFERIOR INFARCT, OLD	Q >35mS, II III aVF
QRSD	81	. PROBABLE ANTEROSEPTAL INFARCT, RECENT	Q, ST>0.15mV, T neg, V1-V2
QT	402	. BASELINE WANDER IN LEAD(S) V5,V6	
QTcB	428		
QTcF	419		
--AXIS--			
P	-49		
QRS	-44	- ABNORMAL ECG -	
T	99		

12 Lead; Standard Placement Unconfirmed Diagnosis



Device: Speed: 25 mm/sec Limb: 10 mm/mV Chest: 10.0 mm/mV F 60~ 0.15-150 Hz 100B CL P?